Bronchiectasis with exudate filling the lumen of an ectatic bronchus



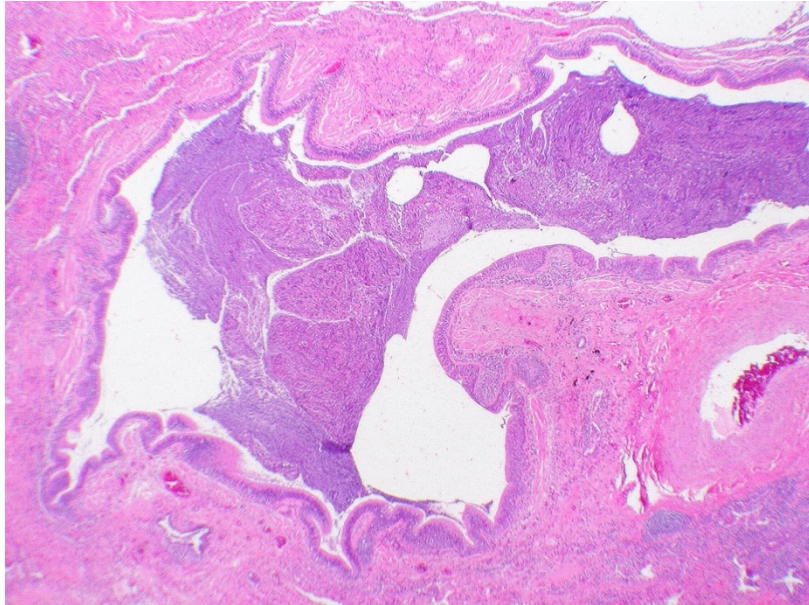

Dilated bronchi with thickened walls

